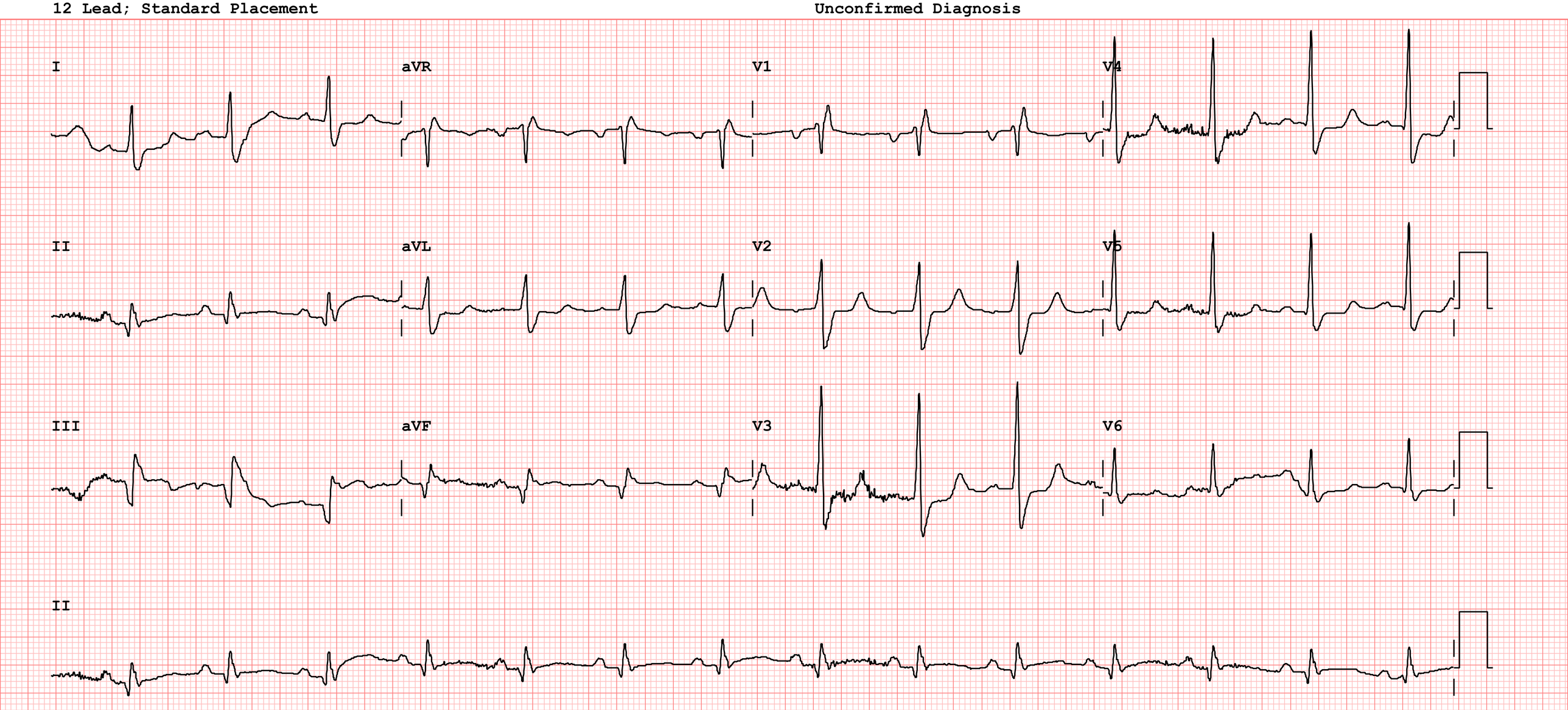
MERUGU LAKSHMAIAH 19/03/2024 13:39:31

70 Years Male SRINIVASA HEART CENTRE,HNK,WGL.

| | | | |
|---|---|---|---|
| Rate | 86 | . SINUS RHYTHM | normal P axis, V-rate 50- 99 |
| RR | 698 | . PROBABLE LEFT ATRIAL ENLARGEMENT | P >50mS, <-0.10mV V1 |
| PR | 179 | . RIGHT BUNDLE BRANCH BLOCK | QRSd>120, terminal axis(90,270) |
| QRSD | 150 | . PROBABLE INFERIOR INFARCT, RECENT | Q>25mS, ST>0.07mV, T neg, II-aVF |
| QT | 434 | | |
| QTcB | 519 | | |
| QTcF | 489 | | |
| --AXIS-- | | | |
| P | 47 | | |
| QRS | 18 | | |
| T | 45 | | |

- ABNORMAL ECG -

12 Lead; Standard Placement Unconfirmed Diagnosis




Device: Speed: 25 mm/sec Limb: 10 mm/mV Chest: 10.0 mm/mV F 60~ 0.15-150 Hz 100B CL P?